

Systematic Review



# Associations of Atrioventricular Blocks and Other Arrhythmias in Patients with Lyme Carditis: A Systematic Review and Meta-Analysis

Nismat Javed <sup>1</sup>, Eduard Sklyar <sup>1,2</sup> and Jonathan N. Bella <sup>1,2,\*</sup>

- <sup>1</sup> BronxCare Health System, Bronx, NY 10457, USA; nismatjaved@gmail.com (N.J.); esklyar@bronxcare.org (E.S.)
- <sup>2</sup> Icahn School of Medicine at Mount Sinai, New York, NY 10029, USA
- \* Correspondence: jbella@bronxcare.org; Tel.: +1-718-518-5222

Abstract: Lyme disease often leads to cardiac injury and electrophysiological abnormalities. This study aimed to explore links between atrioventricular blocks and additional arrhythmias in Lyme carditis patients. This systematic review and meta-analysis of existing literature was performed from 1990 to 2023, and aimed to identify cases of Lyme carditis through serology or clinical diagnosis with concomitant arrhythmias. Pubmed and Web of Science were searched using appropriate MESH terms. Patients were divided into groups with atrioventricular blocks and other arrhythmias for cardiovascular (CV) outcome assessment. A total of 110 cases were analyzed. The majority (77.3%) were male, with mean age =  $39.65 \pm 14.80$  years. Most patients presented within one week of symptom onset (30.9%). Men were more likely to have first-degree atrioventricular blocks (OR = 1.36 [95%) CI 1.12–3.96], p = 0.01; these blocks tended to be reversible in nature (OR = 1.51 [95% CI 1.39–3.92], p = 0.01). Men exhibited a higher likelihood of experiencing variable arrhythmias (OR = 1.31 [95%) CI 1.08–2.16], p < 0.001). Ventricular and supraventricular arrhythmias were more likely to exhibit instability (OR = 0.96 [95% CI 0.81–1.16] p = 0.01) and variability (OR = 1.99 [95% CI 0.47–8.31], p < 0.001). Men with Lyme carditis are likely to present with various atrioventricular blocks. These atrioventricular blocks are benign, and follow a predictable and stable clinical course. Further large-scale studies are warranted to confirm these associations.

Keywords: Lyme carditis; atrioventricular blocks; outcomes; management

## 1. Introduction

Lyme disease is a prevalent global vector-borne illness, particularly in Europe, Eurasia, and the US. In Europe and Eurasia, the yearly incidence rate is approximately 0.21%, with higher rates in specific areas like northeast Moscow and Western Siberia [1–4]. In the US, between 2008 and 2015, the CDC documented 208,834 confirmed cases and 66,755 probable cases, with July being the peak month for onset [5]. Lyme disease can lead to cardiac complications, with about 1% of patients developing Lyme carditis, typically between June and December of the year following exposure [6,7]. This condition can manifest as atrioventricular block or left ventricular dysfunction, along with ECG abnormalities like T wave irregularities and prolonged QT intervals [8–12]. While antibiotics are effective in treating Lyme disease, they seem less critical in reversing cardiac manifestations, suggesting inflammation as a driving factor in Lyme carditis [13–15]. However, data on risk factors and treatment for Lyme carditis remain limited, highlighting the need for further research.

The objective of the study was to determine associations of atrioventricular blocks and other arrhythmias in patients with Lyme carditis. The study also focuses on demographic characteristics, clinical presentations, treatment, and outcomes of both cohorts with Lyme carditis.



Citation: Javed, N.; Sklyar, E.; Bella, J.N. Associations of Atrioventricular Blocks and Other Arrhythmias in Patients with Lyme Carditis: A Systematic Review and Meta-Analysis. J. Cardiovasc. Dev. Dis. 2024, 11, 131. https://doi.org/10.3390/ jcdd11050131

Academic Editor: Matteo Anselmino

Received: 20 March 2024 Revised: 18 April 2024 Accepted: 20 April 2024 Published: 23 April 2024



**Copyright:** © 2024 by the authors. Licensee MDPI, Basel, Switzerland. This article is an open access article distributed under the terms and conditions of the Creative Commons Attribution (CC BY) license (https:// creativecommons.org/licenses/by/ 4.0/).

## 2. Materials and Methods

## 2.1. Protocol Development and Search Strategy

The protocol was registered in PROSPERO (ID# CRD42023448732) and followed the guidelines of the Preferred Reporting Items for Systematic Reviews and Meta-Analyses (PRISMA) [16]. We implemented the patient, intervention, comparison, and outcomes (PICO) approach for our research query in this study. The keywords employed were: "lyme" [All Fields] AND ("myocarditis" [MeSH Terms] OR "myocarditis" [All Fields] OR "carditis" [All Fields]) AND ("arrhythmia s" [All Fields] OR "arrhythmias, cardiac" [MeSH Terms]) OR ("arrhythmias" [All Fields] AND "cardiac" [All Fields]) OR ("cardiac arrhythmias" [All Fields] OR "arrhythmias" [All Fields] OR "arrhythmias" [All Fields]).

#### 2.2. Data Extraction

Our search was conducted on PubMed and Web of Science using Boolean operators ("OR", "AND"). This systematic review incorporated articles written in English over the past three decades that met the following inclusion standards: (1) articles that addressed Lyme carditis or arrhythmias in patients with a confirmed Lyme disease diagnosis via serology or clinical symptoms; and (2) articles that specifically detailed interventions used for patients with arrhythmias in Lyme carditis and their results. Employing the PICO approach, we evaluated patients diagnosed with Lyme carditis. The interventions referred to the treatment strategies applied (such as antibiotic treatments and pacemaker implantation). The outcome variables included mortality, arrhythmia reversibility, clinical symptoms, and reversibility duration, which were compared with patients without AV block arrhythmias. To reduce population bias and enhance qualitative variable measurements, the systematic review included observational studies and case reports. The initial search yielded 164 articles from PubMed and 9300 articles from Google Scholar. After removing duplicates, two independent reviewers screened the remaining studies based on the inclusion criteria, initially reviewing abstracts and then full-text articles if criteria were met (N.J. and J.N.B.). Zotero (version 6) and Rayyan (version 2016) software were used for this process. A third reviewer was brought in to resolve any possible disputes (E.S.). One reviewer (N.J.) extracted details about the study design, publication year, study location, journal of publication, demographic data, initial symptoms, diagnostic characteristics, types of arrhythmias, management, and outcomes from the records. The collected data was then double-checked for its accuracy and completeness. Studies were excluded from the analysis if translations or complete articles were unavailable, or if the information about devicespecific characteristics was incomplete. Non-peer-reviewed papers were also omitted. The initial data was logged into an Excel spreadsheet, and the final analysis included 68 studies. These findings are illustrated in Figure 1.

STATA version 18 was used to perform the statistical analysis. Continuous variables were expressed as mean  $\pm$  standard deviation. Qualitative variables were represented by frequencies or percentages. Statistical tests such as chi-square, independent t-test, and analysis of variance were employed. To identify predictors for multiple outcomes, logistic regression models were utilized. A *p*-value of less than 0.05 was deemed significant.

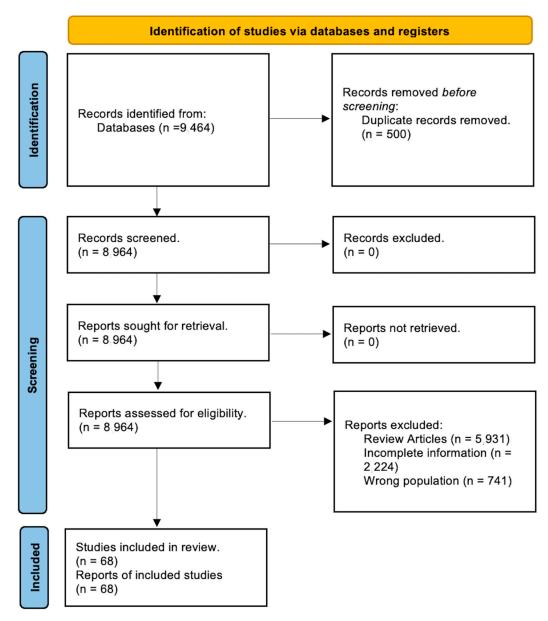

Figure 1. PRISMA diagram reviewing all studies.

## 3. Results

## 3.1. Demographic and Clinical Characteristics

The analysis encompassed a total of 68, comprising 5 case series and 63 case reports. The cumulative number of cases considered in the review amounted to 110. Predominantly, the cases were male, accounting for 78.10% of the total. The mean age of the study population was  $39.65 \pm 14.80$  years. Detailed information regarding data extraction from the articles is provided in Table S1 [17–84]. Most commonly, patients had presented with electrophysiological abnormalities within 2 weeks of initial symptoms (40.9%). Prior comorbidities had been discussed for 27 cases; hypertension was present in 13.6% of the cases. Syncope was present in 32/110 cases (29.1%), followed by palpitations in 14/110 cases (12.7%) and dizziness in 8/110 cases (7.3%).

## 3.2. Laboratory Investigations, Electrocardiogram- and Echocardiogram-Based Features

As can be seen in Table 1, most of the cases were hemodynamically stable on presentation (104/110 cases). Echocardiographic findings were not documented for many cases (55/110 cases).

## Table 1. Features on presentation.

		1			
Authors	Vitals	Labs	Electrocardiogram	Echocardiogram	
Wan et al. [17]	Stable	NA	3-complete block, 2-2:1 AV block	<ol> <li>mild right ventricular dilation</li> <li>focal myocarditis and diastolic dysfunction.</li> <li>No LVEF reported</li> </ol>	
Zainal et al. [18]	Stable	Normal	Atrial fibrillation with RVR	No LVEF reported	
Gazendam et al. [19]	Stable	Normal	Sick Sinus Syndrome	LVEF: 60%	
Esfandiari et al. [20]	Unstable	High troponin	Ventricular Tachycardia > cardiac arrest	moderately reduced left ventricular systolic function (LVEF: 40–45%) with mild diffuse hypokinesis, abnormal septal motion, and a mildly dilated right ventricular cavity with mildly reduced systolic function.	
Franco-Avecilla et al. [21]	Stable	Normal	1st degree AV block	No LVEF reported	
Bamgboje et al. [22]	Stable	Normal	3rd degree AV block	LVEF: 60%	
Zaid et al. [23]	Stable	Normal	Complete heart block	LVEF > 50%	
Arroja et al. [24]	Stable	Leukocytosis	1st degree block	No LVEF reported	
Kannangara et al. [25]	Stable	Normal	3rd degree AV block	LVEF: 60%	
Rojas-Marte et al. [26]	Stable	Normal	AV disassociation and ventricular escape rhythm	No LVEF reported	
Khetpal et al. [27]	Stable	Normal	Atrial flutter with slow ventricular response	No LVEF reported	
Wang et al. [28]	Stable	Normal	Junctional rhythm	No LVEF reported	
Yoon et al. [29]	Unstable	Leukocytosis, AKI	Ventricular Tachycardia	No LVEF reported	
Dobbs et al. [30]	Unstable	Leukocytosis	Junctional rhythm	No LVEF reported	
Beach et al. [31]	Stable	None	Paroxysmal junctional tachycardia	No LVEF reported	
Shabbir et al. [32]	Stable	None	Atrial fibrillation	No LVEF reported	
Kennel et al. [33]	Stable	None	Atrial fibrillation	No LVEF reported	
Brunner et al. [34]	Stable	High troponin	Type II AV block	LVEF was normal	
Greenberg et al. [35]	Stable	None	Fascicular tachycardia	No LVEF reported	
Siebenlist et al. [36]	Stable	None	Complete heart block	No LVEF reported	
Rostoff et al. [37]	Stable	None	Complete heart block	LVEF: 45%	

Authors	Vitals	Labs	Electrocardiogram	Echocardiogram	
Aringer et al. [38]	Stable	None	AV type 2 heart block No LVEF reported		
Aringer et al. [38]	Stable	None	AV type 2 heart block No LVEF reported		
Vasiljević et al. [39]	Stable	None	AV block type 2 (x2), AV block type 3	No LVEF reported Enlarged atrium	
Panic et al. [40]	Stable	None	AV block type 2	No LVEF reported, Mitral and tricuspid regurgitation	
Dam et al. [41]	Stable	None	AV block type 3	No LVEF reported	
Manek et al. [42]	Stable	None	Complete heart block	No LVEF reported	
Nutt et al. [43]	Stable	None	1st degree AV block	No LVEF reported	
Khalil et al. [44]	Stable	None	Fascicular tachycardia	No LVEF reported	
Mayer et al. [45]	Stable	None	Junctional rhythm	No LVEF reported	
Jensen et al. [46]	Stable	None	Torsades de pointes	No LVEF reported	
Jiménez-Castillo RA et al. [47]	Stable	None	3rd degree AV block	No LVEF reported	
Lórincz et al. [48]	Stable	Leukocytosis	3rd degree AV block	No LVEF reported	
Vlay et al. [49]	Stable	Leukocytosis	Ventricular Tachycardia	No LVEF reported, LVEDP high	
Munk et al. [50]	Stable	Leukocytosis	3rd degree AV block	No LVEF reported, LVEDP high	
Dernedde et al. [51]	Stable	High troponin, transaminitis	Supraventricular tachycardia	LVEF—38%	
Isath et al. [52]	Stable	None	AV block	Complete regression of wall motion	
Timmer et al. [53]	Stable	None	3rd degree AV block	No LVEF reported	
Clinckaert et al. [54]	Stable	Elevated CRP and leukocytosis	3rd degree AV block	LVEF was Normal	
Zande et al. [55]	Stable	Elevated CRP	2nd degree AV block	LVEF was normal	
Matthiae et al. [56]	Stable	None	2nd degree AV block	No LVEF reported	
Xanthos et al. [57]	Unstable	Elevated CRP and leukocytosis	1st degree AV block > 2:1 AV block > 3rd degree AV block	No LVEF reported	
Rosenfeld et al. [58]	Stable	Elevated ESR	3rd degree AV block	No LVEF reported	

Table 1. Cont.

Authors	Vitals	Labs	Electrocardiogram	Echocardiogram
Wenger et al. [59]	Stable	Elevated CRP	3rd degree AV block > asystole	No LVEF reported, mild to moderate mitral regurgitation
Bhattacharya et al. [60]	Stable	Elevated CRP and high troponin	Atrial fibrillation > AV block	No LVEF reported
Lo et al. [61]	Unstable	None	1st degree AV block	No LVEF reported
Semmler et al. [62]	Stable	None	3rd degree AV block	No LVEF reported
Chauhan et al. [63]	Unstable	None	3rd degree AV block	No LVEF reported
Franck et al. [64]	Unstable	None	1st degree AV block	LVEF: Normal
Brownstein et al. [65]	Stable	None	Sinus arrest	LVEF: Normal
Prochnau et al. [66]	Stable	Leukocytosis	1st degree AV block with ventricular asystole	LVEF: Normal
Semproni et al. [67]	Unstable	Elevated D-dimer and CRP high	1st degree AV block	LVEF: Normal
Konopka et al. [68]	Stable	Elevated lactate and metabolic acidosis	3rd degree AV block > PEA	No LVEF reported
Marx et al. [69]	Unstable	Leukocytosis, elevated CRP	Atrial fibrillation with AV block	No LVEF reported
Marx et al. [69]	Unstable	Normal	1st degree AV block	No LVEF reported
Kaczmarek et al. [70]	Stable	Leukocytosis	Ventricular tachycardia	No LVEF reported
Patel et al. [71]	Developed heart failure	NA	Complete block 6, AVB Mobitz type 8, Wenckebach 2, fluctuating AVB 12/16	LVEF—56.2%
Reznick et al. [72]	Stable	Anemia, high ESR and CRP	1st degree AV block > atrial flutter	No LVEF reported, left ventricular function, severe mitral regurgitation (3+) and a dilated left atrium
Cary et al. [73]	Unstable			No LVEF reported

Table 1. Cont	•
---------------	---

Authors	Vitals	Labs	Electrocardiogram	Echocardiogram
	Stable			No LVEF reported
	Stable	Leukocytosis	Complete 3rd heart block	LVEF—70%
	Stable	NA	Complete 3rd heart block	No LVEF reported
	Stable		Complete 3rd heart block, 1st degree AV block, Wenckebach block	LVEF—51%
	Stable		Complete 3rd heart block, 1st degree AV block, Wenckebach block	LVEF—72%
	Stable		Complete 3rd heart block, 1st degree AV block, Wenckebach block	No LVEF reported
	Stable		Complete 3rd AV block	No LVEF reported
	Stable		Complete 3rd AV block	No LVEF reported
Steere et al. [74]	Stable		Complete 3rd heart block, 1st degree AV block, Wenckebach block	No LVEF reported
	Stable	Elevated ESR	Complete 3rd heart block, 1st degree AV block, Wenckebach block	No LVEF reported
	Stable		Complete 3rd heart block, 1st degree AV block, Wenckebach block	No LVEF reported No echo done
	Stable		1st degree AV block, Wenckebach	No LVEF reported
	Stable		1st degree AV block, Wenckebach	No LVEF reported
	Stable		1st degree AV block	LVEF-47%
	Stable		1st degree AV block	LVEF 62%
	Stable		1st degree AV block	LVEF 74%
	Stable		1st degree AV block	No LVEF reported
	Stable		1st degree AV block	LVEF 70%
	Stable		1st degree AV block	No LVEF reported
Muhammad et al. [75]	Stable	NA	1st degree AV block	No LVEF reported
Baron et al. [76]	Stable	NA	1st degree AV block	No LVEF reported

Table 1. Cont.

	Table 1. Cont.				
Authors	Vitals	Labs	Electrocardiogram	Echocardiogram	
Büscher et al. [77]	Stable	NA	1st degree AV block	LVEF 72%	
Rubin et al. [78]	Stable	NA	2nd degree AV block type 1 or type 2	No LVEF reported	
Wagner et al. [79]	Stable	NA	Complete heart block	No LVEF reported	
Kaczmarek et al. [80]	Stable	NA	2nd degree SA exit block showing typical Wenckebach periodicity with gradually shortening PP intervals	No LVEF reported	
Celorio et al. [81]	Stable	NA	Complete AV block > Wenckebach > RBBB > LBBB	No LVEF reported	
Kashou et al. [82]	Stable	NA	Complete 3rd AV block	No LVEF reported	
Kashou et al. [82]	Stable	Elevated CKMB, ESR, proBNP, d-dimer	3rd degree AV block > 2nd degree type 2 > RBBB	No LVEF reported	
Riaz et al. [83]	Stable	NA	Complete AV block	No LVEF reported	
Legatowicz-Koprowska et al. [84]	Stable	NA	AV block type 2	No LVEF reported	

AV—atrioventricular block, NA—not applicable, RBBB—right bundle branch block, LBBB—left bundle branch block, LVEF—left ventricular ejection fraction, ESR—erythrocyte sedimentation rate.

Troponinemia was observed in 4/110 cases. Increased inflammation was observed in 9/110 cases. Diastolic dysfunction was observed in 11/110 cases. Systolic dysfunction was observed in 5/110 cases. Most of the patients presented with first-degree (25/110) or complete atrioventricular block (24/110).

#### 3.3. Management

As may be seen in Table S2, most of the cases were managed with antibiotics (70/110; 63.6%). Pacing was needed for 22/110 cases. The arrhythmias resolved with treatment in 88/110 cases. Six patients died during the course of illness.

#### 3.4. Subgroup Analysis

The subgroup analyses are detailed in Tables 2 and 3.

Variable	aOR [95% CI]	<i>p</i> -Value
Syncope	3.60 [1.31–9.96]	0.01
Time to resolution	1.37 [1.17-4.04]	< 0.001
Variable arrhythmia	1.31 [1.08–2.16]	< 0.001
Stability	1.82 [1.47–7.02]	0.04
Reversibility	1.51 [1.39–3.92]	0.01
Use of NSAIDs	1.07 [0.32–3.57]	0.75
Use of ceftriaxone	0.66 [0.25–1.80]	0.84
Use of doxycycline	0.33 [0.09–0.75]	< 0.05

Table 2. Characteristics of atrioventricular blocks in men.

Table 3. Characteristics of atrioventricular blocks and other arrhythmias.

¥7 · 11	AV Block	Non-AV-Block	u Value
Variable	aOR [95% CI]	aOR [95% CI]	<i>p</i> -Value
Syncope	1.56 [1.51-4.76]	0.89 [0.79–1.01]	0.01
Time to resolution	0.01 [0.00-0.14]	0.82 [0.69-0.97]	< 0.001
Variability	1.99 [1.47-8.31]	0.88 [0.75-1.04]	< 0.001
Stability	1.27 [1.23-2.12]	0.96 [0.81–1.16]	0.01
Reversibility	1.57 [1.19-2.67]	0.95 [0.59–3.92]	0.01
Use of ceftriaxone	0.81 [0.24-2.69]	1.01 [0.91–1.20]	0.84
Use of doxycycline	2.88 [1.29–3.82]	1.17 [1.02–1.35]	< 0.05

Men were more likely to present with syncope, had a shorter time to resolution, and presented with variable arrhythmias. However, atrioventricular blocks were likely to be stable and reversible. Patients with atrioventricular blocks were likely to present with syncope and had a shorter time to resolution. The abnormalities were more stable and reversible in nature. However, the type of atrioventricular blocks varied.

#### 4. Discussion

Our study had a few key findings. First, the majority were young men with mean age =  $39.65 \pm 14.80$  years. Male sex has been identified has one of the independent predictors of developing Lyme carditis [85–87]. In the US, men and women have been found to have similar odds of developing Lyme disease (50% in men and 50% in women) [88]. In European studies, a preponderance for the female population in developing Lyme disease has been noted. As per the literature, these differences could not be explained by attire, usage of deodorant/perfume, or activities at the time of the tick bite [89]. One of the hypotheses suggested in the study included a variation in neurochemical hormones that leads to varying rates of tick bites [89]. However, this has not been discussed in the literature. Even in studies with relatively equal gender distributions, the risk of developing carditis was higher in men [90]. In our study, younger individuals were at a higher risk

of developing Lyme carditis. However, it was not an independent predictor of development of cardiac abnormalities. This is similar to another study mentioning older age as one of the independent predictors for Lyme carditis [86], particularly due to an increase in comorbidities.

Second, the majority of the patients had presented with atrioventricular blocks (50.9%). A few hypotheses can be considered for this finding, as described by previous models. One of the borrelial proteins, P66, binds to the integrin receptors, resulting in greater extracutaneous dissemination of bacteria and cardiac tropism [91]. Similarly, one of the proteoglycans called decorin-binding protein causes colonization of the heart. However, this impact has been studied in murine models, and more investigations are needed to determine the long-lasting effects of the proteins [92,93]. Men were more likely to have atrioventricular blocks that were stable and reversible. As observed in another study, men had a longer AV block cycle in supraventricular arrhythmias (371  $\pm$  76 ms vs. 330  $\pm$  52 ms, p = 0.02) compared to women [92]. More ventriculoatrial dissociation was observed in men [94]. Additionally, the previous literature also suggests that men have a preponderance to develop atrioventricular block regardless of age, as discussed in a Chinese study. Men were 2.44-fold more likely to develop atrioventricular block after adjusting for age [95]. This implies that, in men, PR interval representing both autonomic and structural cardiac abnormalities indicated progressive fibrosis, which is also a measure of advanced age, might be hypothesized to be the causative factor [96].

Limited data exist on antibiotic guidelines for Lyme carditis management. UK guidelines recommend oral doxycycline or amoxicillin for stable patients, and intravenous ceftriaxone for those with hemodynamic compromise or systemic illness, typically for 14 to 21 days. Once-daily administration of ceftriaxone is advantageous [97], but most patients in our study were hospitalized regardless of atrioventricular block type, suggesting a need for revised guidelines. Apart from use of antibiotics, one algorithm discussed use of pacemaker implantation and subsequent explantation. Pacemaker implantation is common for symptomatic bradycardia, especially with high-grade AV blocks, as these are associated with cardiac arrest [7,98]. In Lyme carditis, brief periods of asystole are associated with a worse prognosis, along with escape rhythms featuring a wide QRS complex and fluctuating bundle branch blocks [99]. Pacemaker interrogation should be performed after completion of antibiotic therapy. In cases of refractory ventricular pacing, the pacemaker is usually long-term. In other cases, the Wenckebach point comes into play, with heart rates <80 beats per minute warranting long-term pacemaker placement [100].

Three patients with atrial fibrillation and first-degree atrioventricular block died, while those remaining had associated ventricular arrhythmias; limited data explain this distribution, but prior studies suggest that men with ventricular arrhythmias have a worse prognosis [100].

The main strengths of the study include a gender-based comparison of disease pattern in Lyme carditis, as well as a comparison of the electrophysiological abnormalities. There are a few limitations to the study. Men were in higher numbers in the study, which can produce bias in analysis, despite being adjusted for. Therefore, these findings need to be interpreted in appropriate context. Multiple studies used qualitative measures that could not be compared in a pair-wise fashion, despite producing significant results in the studies discussed. Data about prior histories of comorbidities and echocardiographic findings were limited.

#### 5. Conclusions

The study explored the relationship between Lyme disease and cardiac complications, specifically focusing on atrioventricular blocks and other arrhythmias in Lyme carditis patients. Men were more likely to develop first-degree atrioventricular blocks, often reversible in nature. Additionally, men showed a higher likelihood of experiencing various arrhythmias, with ventricular and supraventricular arrhythmias associated with instability and variability. The study suggests a potential predisposition of men with Lyme carditis

to atrioventricular blocks, highlighting the need for further comprehensive research to confirm these associations.

**Supplementary Materials:** The following supporting information can be downloaded at: https://www.mdpi.com/article/10.3390/jcdd11050131/s1, Table S1: Demographic and clinical characteristics, Table S2: Management and outcomes.

Author Contributions: Conceptualization, N.J. and E.S.; methodology, N.J.; software, N.J.; validation, E.S. and J.N.B.; formal analysis, N.J.; investigation, N.J.; resources, E.S. and J.N.B.; data curation, N.J.; writing—original draft preparation, N.J.; writing—review and editing, N.J., E.S. and J.N.B.; visualization, N.J.; supervision, J.N.B. and E.S.; project administration, E.S. and J.N.B. All authors have read and agreed to the published version of the manuscript.

Funding: This research received no external funding.

Institutional Review Board Statement: Not applicable.

Informed Consent Statement: Not applicable.

Data Availability Statement: Data is available on request addressed to the corresponding author.

Conflicts of Interest: The authors declare no conflicts of interest.

## References

- 1. Smith, R.; Takkinen, J. Lyme borreliosis: Europe-wide coordinated surveillance and action needed? *Eurosurveillance* 2006, 11, 2977. [CrossRef]
- 2. Korenberg, E.I. Comparative ecology and epidemiology of lyme disease and tick-borne encephalitis in the former Soviet Union. *Parasitol. Today* **1994**, *10*, 157–160. [CrossRef] [PubMed]
- 3. EpiNorth. A Co-Operation Project for Communicable Disease Control in Northern Europe. EpiNorth Data: Lyme Borreliosis. 2014. Available online: http://www.epinorth.org (accessed on 4 January 2024).
- 4. WHO Workshop on Lyme Borreliosis Diagnosis and Surveillance, Warsaw, Poland, 20–22 June 1995 (who/cds/vph/95141-1); World Health Organization: Geneva, Switzerland, 1995.
- 5. Hu, L.T. In the clinic: Lyme disease. Ann. Intern. Med. 2012, 157, ITC2-2-ITC2-16. [CrossRef]
- 6. Shen, R.V.; McCarthy, C.A. Cardiac Manifestations of Lyme Disease. Infect. Dis. Clin. N. Am. 2022, 36, 553–561. [CrossRef]
- 7. Krause, P.J.; Bockenstedt, L.K. Cardiology patient pages. Lyme disease and the heart. Circulation 2013, 127, e451-e454. [CrossRef]
- 8. Forrester, J.D.; Mead, P. Third-degree heart block associated with lyme carditis: Review of published cases. *Clin. Infect. Dis.* **2014**, 59, 996–1000. [CrossRef] [PubMed]
- Kubánek, M.; Šramko, M.; Berenová, D.; Hulínská, D.; Hrbáčková, H.; Malušková, J.; Lodererová, A.; Málek, I.; Kautzner, J. Detection of Borrelia burgdorferi sensu lato in endomyocardial biopsy specimens in individuals with recent-onset dilated cardiomyopathy. *Eur. J. Heart Fail.* 2012, 14, 588–596. [CrossRef]
- 10. Costello, J.M.; Alexander, M.E.; Greco, K.M.; Perez-Atayde, A.R.; Laussen, P.C. Lyme carditis in children: Presentation, predictive factors, and clinical course. *Pediatrics* **2009**, *123*, e835–e841. [CrossRef] [PubMed]
- 11. Cox, J.; Krajden, M. Cardiovascular manifestations of Lyme disease. Am. Heart J. 1991, 122, 1449–1455. [CrossRef]
- 12. McAlister, H.F.; Klementowicz, P.T.; Andrews, C.; Fisher, J.D.; Feld, M.; Furman, S. Lyme carditis: An important cause of reversible heart block. *Ann. Intern. Med.* **1989**, *110*, 339–345. [CrossRef]
- 13. Shen, R.V.; McCarthy, C.A.; Smith, R.P. Lyme Carditis in Hospitalized Children and Adults, a Case Series. *Open Forum Infect. Dis.* **2021**, *8*, ofab140. [CrossRef] [PubMed]
- 14. van der Linde, M.R.; Crijns, H.J.; Lie, K.I. Transient complete AV block in Lyme disease: Electrophysiologic observations. *Chest* **1989**, *96*, 219–221. [CrossRef] [PubMed]
- Lantos, P.M.; Rumbaugh, J.; Bockenstedt, L.K.; Falck-Ytter, Y.T.; Aguero-Rosenfeld, M.E.; Auwaerter, P.G.; Baldwin, K.; Bannuru, R.R.; Belani, K.K.; Bowie, W.R.; et al. Clinical Practice Guidelines by the Infectious Diseases Society of America (IDSA), American Academy of Neurology (AAN), and American College of Rheumatology (ACR): 2020 Guidelines for the Prevention, Diagnosis and Treatment of Lyme Disease. *Clin. Infect. Dis.* 2021, 72, e1–e48. [CrossRef] [PubMed]
- Page, M.J.; McKenzie, J.E.; Bossuyt, P.M.; Boutron, I.; Hoffmann, T.C.; Mulrow, C.D.; Shamseer, L.; Tetzlaff, J.M.; Akl, E.A.; Brennan, S.E.; et al. The PRISMA 2020 statement: An updated guideline for reporting systematic reviews. *BMJ* 2021, 372, n71. [CrossRef]
- 17. Wan, D.; Blakely, C.; Branscombe, P.; Suarez-Fuster, L.; Glover, B.; Baranchuk, A. Lyme Carditis and High-Degree Atrioventricular Block. *Am. J. Cardiol.* **2018**, *121*, 1102–1104. [CrossRef] [PubMed]
- Zainal, A.; Hanafi, A.; Nadkarni, N.; Mubasher, M.; Lingutla, D.; Hoefen, R. Lyme carditis presenting as atrial fibrillation. *BMJ Case Rep.* 2019, 12, e228975. [CrossRef]

- 19. Gazendam, N.; Yeung, C.; Baranchuk, A. Lyme carditis presenting as sick sinus syndrome. J. Electrocardiol. 2020, 59, 65–67. [CrossRef] [PubMed]
- Esfandiari, N.; Beebe-Peat, T.; Quinlan, A.; Wagner, B.; Wark, T.; Lobel, R. Lyme Carditis Complicated by Polymorphic Ventricular Tachycardia and Cardiac Arrest: A Case Report. J. Investig. Med. High Impact Case Rep. 2022, 10, 23247096221098333. [CrossRef] [PubMed]
- 21. Franco-Avecilla, D.; Yeung, C.; Baranchuk, A. Lyme carditis presenting with an atypical rash. CMAJ 2020, 192, E584. [CrossRef]
- 22. Bamgboje, A.; Akintan, F.O.; Gupta, N.M.; Kaur, G.; Pekler, G.; Mushiyev, S. Lyme Carditis: A Reversible Cause of Acquired Third-Degree AV Block. *Am. J. Case Rep.* **2021**, *22*, e927885. [CrossRef]
- 23. Zaid, J.M.; Lingel, J.M.; Scheinthal, E.; Foster, M.; Ragupathi, L.; Russo, A.M. Lyme Carditis Presenting With Complete Heart Block and Wide Complex Escape Rhythm. *Tex Heart Inst. J.* **2022**, *49*, e207515. [CrossRef] [PubMed]
- 24. Arroja, J.D.; Fassa, A.A.; Zimmermann, M. Atteinte cardiaque de ta maladie de Lyme [Lyme carditis]. *Rev. Med. Suisse* 2015, 11, 563–568. [PubMed]
- Kannangara, D.W.; Sidra, S.; Pritiben, P. First case report of inducible heart block in Lyme disease and an update of Lyme carditis. BMC Infect. Dis. 2019, 19, 428. [CrossRef] [PubMed]
- Rojas-Marte, G.; Chadha, S.; Topi, B.; Hollander, G.; Shani, J. Heart block and Lyme carditis. QJM 2014, 107, 771–772. [CrossRef] [PubMed]
- Khetpal, V.; Wark, T.W.; Masel, R.; Tran, C.T.; Haines, P. A 34-Year-Old Woman with Third-Degree Heart Block and Atrial Flutter Associated with Lyme Carditis: A Case Report. Am. J. Case Rep. 2021, 22, e933789. [CrossRef] [PubMed]
- Wang, C.; Chacko, S.; Abdollah, H.; Baranchuk, A. Treating Lyme carditis high-degree AV block using a temporary-permanent pacemaker. *Ann. Noninvasive Electrocardiol.* 2019, 24, e12599. [CrossRef] [PubMed]
- 29. Yoon, E.C.; Vail, E.; Kleinman, G.; Lento, P.A.; Li, S.; Wang, G.; Limberger, R.; Fallon, J.T. Lyme disease: A case report of a 17-year-old male with fatal Lyme carditis. *Cardiovasc. Pathol.* **2015**, *24*, 317–321. [CrossRef] [PubMed]
- 30. Dobbs, L.B.; Mugmon, M.A. Wenckebach responsive to cephalosporins—It must be Lyme carditis. *J. Community Hosp. Intern. Med. Perspect.* **2013**, *3*, 23013. [CrossRef]
- 31. Beach, C.M.; Stewart, E.; Marcuccio, E.; Beerman, L.; Arora, G. Lyme carditis presenting as paroxysmal junctional tachycardia and complete atrioventricular block in an adolescent. *J. Electrocardiol.* **2023**, *76*, 14–16. [CrossRef]
- 32. Shabbir, M.A.; Saad Shaukat, M.H.; Arshad, M.H.; Sacco, J. Lyme carditis presenting as atrial fibrillation in a healthy young male. *BMJ Case Rep.* **2019**, *12*, e229261. [CrossRef]
- 33. Kennel, P.J.; Parasram, M.; Lu, D.; Zisa, D.; Chung, S.; Freedman, S.; Knorr, K.; Donahoe, T.; Markowitz, S.M.; Halazun, H. A Case of Lyme Carditis Presenting with Atrial Fibrillation. *Case Rep. Cardiol.* **2018**, *2018*, 5265298. [CrossRef] [PubMed]
- 34. Brunner, F.J.; Blankenberg, S.; Sydow, K. Digital camera revealed infection with Borrelia burgdorferi as a cause of reversible total AV block in a 42 year old man. *Int. J. Cardiol.* **2014**, *177*, e165–e166. [CrossRef] [PubMed]
- 35. Greenberg, Y.J.; Brennan, J.J.; Rosenfeld, L.E. Lyme myocarditis presenting as fascicular tachycardia with underlying complete heart block. *J. Cardiovasc. Electrophysiol.* **1997**, *8*, 323–324. [CrossRef] [PubMed]
- Siebenlist, D.; Hahn, M.; Gattenlöhner, W. Transitorischer AV-Block als kardiale Manifestation der Lyme-Krankheit [Transitory AV block as a cardiac manifestation of Lyme disease]. *Dtsch. Med. Wochenschr.* 1991, 116, 1549–1552. (In German) [CrossRef] [PubMed]
- Rostoff, P.; Konduracka, E.; El Massri, N.; Gackowski, A.; Kruszec, P.; Zmudka, K.; Piwowarska, W. Boreliozowe zapalenie serca manifestujace sie jako ostry zespół wieńcowy [Lyme carditis presenting as acute coronary syndrome: A case report]. *Kardiol. Pol.* 2008, 66, 420–425. (In Polish) [PubMed]
- Aringer, M.; Pirich, C.; Wenger, S.; Kiener, H.P.; Machold, K.; Stanek, G.; Graninger, W.B. AV-Block II und Arthritis als Manifestationen der Lyme-Borreliose [AV-block II and arthritis as manifestations of Lyme borreliosis]. *Wien Med. Wochenschr.* 1995, 145, 195–196. (In Germany)
- Vasiljević, Z.; Dmitrović, R.; Naumović, Z.; Ostojić, M.; Radosavljević, M.; Karadzić, A.; Prostran, M.; Colić, M. Common form of Lyme borreliosis carditis--complete heart block with syncope: Report on 3 cases. *Cardiology* 1996, 87, 76–78. [CrossRef]
- 40. Panic, G.; Stanulovic, V.; Popov, T. Atrio-ventricular block as the first presentation of disseminated Lyme disease. *Int. J. Cardiol.* **2011**, *150*, e104–e106. [CrossRef]
- 41. Dam, E.P.; Jonker, D.R.; Hoorntje, J.C. Temporary decrease in heart rate in Lyme carditis during treatment with antibiotics. *Heart* **1996**, *76*, 289–290. [CrossRef]
- 42. Manek, M.; Kulkarni, A.; Viera, A. Hint of Lyme, an uncommon cause of syncope. *BMJ Case Rep.* 2014, 2014, bcr2013201547. [CrossRef]
- 43. Nutt, C.T.; Bersell, K.R. Syncope Due to Complete Heart Block-A Ticking Time Bomb. *JAMA Intern. Med.* 2021, 181, 113–114. [CrossRef]
- 44. Khalil, S.; Padala, S.K.; Hui, C.M.; Steckman, D.A.; Sidhu, M.S.; Torosoff, M.T. Lyme Carditis in the Fast Lane: From Alternating Bundle Branch Block to Asystole in 12 Hours. *Conn. Med.* **2015**, *79*, 517–520. [PubMed]
- 45. Mayer, W.; Kleber, F.X.; Wilske, B.; Preac-Mursic, V.; Maciejewski, W.; Sigl, H.; Holzer, E.; Doering, W. Persistent atrioventricular block in Lyme borreliosis. *Klin. Wochenschr.* **1990**, *68*, 431–435. [CrossRef] [PubMed]

- 46. Jensen, T.B.; Dalsgaard, D.; Johansen, J.B. [Cardiac arrest due to torsades de pointes ventricular tachycardia in a patient with Lyme carditis]. *Ugeskr. Laeger* **2014**, *176*, V03140168. (In Danish)
- Jiménez-Castillo, R.A.; Carrizales-Sepúlveda, E.F.; Vera-Pineda, R.; Herrera-Elizondo, J.L.; García-Sarreón, A.; Reyes-Mondragón, A.L.; Mercado-Domínguez, E.; Marfil-Rivera, L.J. A tick beat in the electrocardiogram: Persistent third degree block as only manifestation of Lyme disease. J. Electrocardiol. 2019, 52, 109–111. [CrossRef]
- 48. Lórincz, I.; Lakos, A.; Kovács, P.; Várvölgyi, C.; Polgár, P.; Wórum, F. Temporary pacing in complete heart block due to Lyme disease: A case report. *Pacing Clin. Electrophysiol.* **1989**, *12*, 1433–1436. [CrossRef] [PubMed]
- 49. Vlay, S.C.; Dervan, J.P.; Elias, J.; Kane, P.P.; Dattwyler, R. Ventricular tachycardia associated with Lyme carditis. *Am. Heart J.* **1991**, 121, 1558–1560. [CrossRef]
- Munk, P.S.; Ørn, S.; Larsen, A.I. Lyme carditis: Persistent local delayed enhancement by cardiac magnetic resonance imaging. *Int. J. Cardiol.* 2007, 115, e108–e110. [CrossRef]
- 51. Dernedde, S.; Piper, C.; Kühl, U.; Kandolf, R.; Mellwig, K.P.; Schmidt, H.K.; Horstkotte, D. Borrelien-Myokarditis als seltene Differentialdiagnose des akuten Vorderwandinfarktes [The Lyme carditis as a rare differential diagnosis to an anterior myocardial infarction]. *Clin. Res. Cardiol.* **2002**, *91*, 1053–1060. (In German) [CrossRef]
- 52. Isath, A.; Padmanabhan, D.; Naksuk, N.; Kella, D.; Friedman, P. Leadless pacemaker used as long-term temporary therapy in Lyme carditis with high-grade atrioventricular block. *Europace* **2019**, *21*, 8. [CrossRef]
- 53. Timmer, S.A.; Boswijk, D.J.; Kimman, G.P.; Germans, T. A case of reversible third-degree AV block due to Lyme carditis. *J. Electrocardiol.* **2016**, *49*, 519–521. [CrossRef] [PubMed]
- 54. Clinckaert, C.; Bidgoli, S.; Verbeet, T.; Attou, R.; Gottignies, P.; Massaut, J.; Reper, P. Peroperative cardiogenic shock suggesting acute coronary syndrome as initial manifestation of Lyme carditis. *J. Clin. Anesth.* **2016**, *35*, 430–433. [CrossRef]
- 55. van der Zande, J.M.J.; Baarsma, M.E.; Grundeken, M.J.; Verhaar, N.; Kok, W.E.M.; Hovius, J.W. Tweedegraads atrioventriculair blok door lymeziekte [Second-degree atrioventricular block caused by Lyme disease]. *Ned. Tijdschr. Geneeskd.* 2020, 164, D4214. (In Dutch) [PubMed]
- 56. Matthiae, D.; Kriatselis, C. Kurzatmigkeit und Herzstolpern bei einem 39-jährigen Patienten [Dyspnea and palpitations in a 39-year-old male patient]. *Internist* 2021, *62*, 871–875. (In German) [CrossRef]
- 57. Xanthos, T.; Lelovas, P.; Kantsos, H.; Dontas, I.; Perrea, D.; Kouskouni, E. Lyme carditis: Complete atrioventricular dissociation with need for temporary pacing. *Hell. J. Cardiol.* **2006**, *47*, 313–316.
- 58. Rosenfeld, M.E.; Beckerman, B.; Ward, M.F.; Sama, A. Lyme carditis: Complete AV dissociation with episodic asystole presenting as syncope in the emergency department. *J. Emerg. Med.* **1999**, *17*, 661–664. [CrossRef]
- 59. Wenger, N.; Pellaton, C.; Bruchez, P.; Schläpfer, J. Atrial fibrillation, complete atrioventricular block and escape rhythm with bundle-branch block morphologies: An exceptional presentation of Lyme carditis. *Int. J. Cardiol.* 2012, *160*, e12–e14. [CrossRef]
- 60. Bhattacharya, I.S.; Dweck, M.; Francis, M. Lyme carditis: A reversible cause of complete atrioventricular block. *J. R. Coll. Physicians Edinb.* 2010, *40*, 121–122. [CrossRef] [PubMed]
- 61. Lo, R.; Menzies, D.J.; Archer, H.; Cohen, T.J. Complete heart block due to lyme carditis. J. Invasive Cardiol. 2003, 15, 367–369.
- 62. Semmler, D.; Blank, R.; Rupprecht, H. Complete AV block in Lyme carditis: An important differential diagnosis. *Clin. Res. Cardiol.* **2010**, *99*, 519–526. [CrossRef]
- 63. Chauhan, V.; Chauhan, N.; Chauhan, C.G.; Vaid, M. A young healthy male with syncope and complete heart block. *Scott. Med. J.* **2013**, *58*, e13–e17. [CrossRef] [PubMed]
- 64. Franck, H.; Wollschläger, H. Symptomatische Sinusknotendysfunktion bei Lyme-Karditis [Lyme carditis and symptomatic sinus node dysfunction]. *Clin. Res. Cardiol.* 2003, *92*, 1029–1032. (In German) [CrossRef]
- 65. Brownstein, A.J.; Gautam, S.; Bhatt, P.; Nanna, M. Emergent pacemaker placement in a patient with Lyme carditis-induced complete heart block and ventricular asystole. *BMJ Case Rep.* **2016**, 2016, bcr2016214474. [CrossRef] [PubMed]
- 66. Prochnau, D.; Kühnemund, J.; Heyne, J.P. Reversible high-grade atrioventricular block with septal myocardial edema in Lyme carditis. *Herzschrittmacherther. Elektrophysiol.* **2022**, *33*, 327–329. [CrossRef] [PubMed]
- 67. Semproni, M.; Rusk, R.; Wuerz, T. Fatal Lyme carditis presenting as fluctuating high-grade atrioventricular block. *CMAJ* **2020**, 192, E574–E577. [CrossRef]
- 68. Konopka, M.; Kuch, M.; Braksator, W.; Walczak, E.; Jakuciński, M.; Lipowski, D.; Dłużniewski, M. Unclassified cardiomyopathy or Lyme carditis? A three year follow-up. *Kardiol. Pol.* **2013**, *71*, 283–285. [CrossRef]
- 69. Marx, G.E.; Leikauskas, J.; Lindstrom, K.; Mann, E.; Reagan-Steiner, S.; Matkovic, E.; Read, J.S.; Kelso, P.; Kwit, N.A.; Hinckley, A.F.; et al. Fatal Lyme Carditis in New England: Two Case Reports. *Ann. Intern. Med.* **2020**, *172*, 222–224. [CrossRef]
- Kaczmarek, K.A.; Szwabe, K.; Urbanek, I.; Ptaszynski, P.; Strzelecki, A.; Wranicz, J.K.; Cygankiewicz, I. Prevalence of Lyme Carditis in Patients with Atrioventricular Blocks. *Int. J. Environ. Res. Public Health* 2022, 19, 14893. [CrossRef]
- Patel, L.D.; Schachne, J.S. Lyme Carditis: A Case Involving the Conduction System and Mitral Valve. *Rhode Isl. Med. J.* 2017, 100, 17–20.
- 72. Reznick, J.W.; Braunstein, D.B.; Walsh, R.L.; Smith, C.R.; Wolfson, P.M.; Gierke, L.W.; Gorelkin, L.; Chandler, F.W. Lyme carditis. Electrophysiologic and histopathologic study. *Am. J. Med.* **1986**, *81*, 923–927. [CrossRef]
- 73. Cary, N.R.; Fox, B.; Wright, D.J.; Cutler, S.J.; Shapiro, L.M.; Grace, A.A. Fatal Lyme carditis and endodermal heterotopia of the atrioventricular node. *Postgrad. Med. J.* **1990**, *66*, 134–136. [CrossRef] [PubMed]

- 74. Steere, A.C.; Batsford, W.P.; Weinberg, M.; Alexander, J.; Berger, H.J.; Wolfson, S.; Malawista, S.E. Lyme carditis: Cardiac abnormalities of Lyme disease. *Ann. Intern. Med.* **1980**, *93*, 8–16. [CrossRef] [PubMed]
- 75. Muhammad, S.; Simonelli, R.J. Lyme Carditis: A Case Report and Review of Management. *Hosp. Pharm.* **2018**, *53*, 263–265. [CrossRef] [PubMed]
- 76. Baron, S.; Nepal, S.; Lamichhane, M.; Roseman, H. Unresolved Heart Block in Lyme Carditis: A Case Report. *Cureus* 2022, 14, e29661. [CrossRef] [PubMed]
- Büscher, A.; Doldi, F.; Eckardt, L.; Müller, P. Lyme carditis manifesting with sinoatrial exit block: A case report. *Eur. Heart J. Case Rep.* 2022, 6, ytac022. [CrossRef]
- 78. Rubin, D.A.; Sorbera, C.; Nikitin, P.; McAllister, A.; Wormser, G.P.; Nadelman, R.B. Prospective evaluation of heart block complicating early Lyme disease. *Pacing Clin. Electrophysiol.* **1992**, *15*, 252–255. [CrossRef]
- 79. Wagner, V.; Zima, E.; Gellér, L.; Merkely, B. Krónikus Lyme-infekcióban észlelt akut atrioventricularis blokk [Acute atrioventricular block in chronic Lyme disease]. *Orvosi Hetil.* 2010, 151, 1585–1590. (In Hungarian) [CrossRef]
- Kaczmarek, K.; Deroń, Z.; Janiszewski, T.; Supeł, K.; Ptaszyński, P.; Ruta, J.; Cygankiewicz, I. Całkowity blok przedsionkowokomorowy jako pierwszy objaw boreliozy: Antybiotykoterapia zamiast wszczepienia rozrusznika serca [Complete atrioventricular block as a first symptom of borreliosis: Antibiotic treatment instead of pacemaker implantation]. *Kardiol. Pol.* 2013, 71, 205–207. (In Polish) [CrossRef] [PubMed]
- 81. Batalla Celorio, A.; González Camino, F.; Suárez Suárez, E.; Martínez González, J.; Hevia Nava, S.; Barriales Alvarez, V. Bloqueo auriculoventricular completo transitorio en la enfermedad de Lyme [Complete transitory atrioventricular block in Lyme disease]. *Rev. Esp. Cardiol.* **1999**, *52*, 529–531. (In Spanish) [CrossRef]
- Kashou, A.H.; Braiteh, N.; Kashou, H.E. Reversible atrioventricular block and the importance of close follow-up: Two cases of Lyme carditis. J. Cardiol. Cases. 2018, 17, 171–174. [CrossRef]
- 83. Riaz, S.; Garel, A.; Subedi, A.; Mogadam, E.; Weinberg, A. Third-Degree Atrioventricular Block as the Initial Presentation of Lyme Disease. *Cureus* 2020, *12*, e9574. [CrossRef] [PubMed]
- Legatowicz-Koprowska, M.; Gziut, A.I.; Jezierski, J.; Zabek, J.; Lipowski, D.; Walczak, E.; Prochorec-Sobieszek, M.; Gil, R.J.; Wagner, T. Borelioza serca—Gorzka lekcja czy spóźniony sukces diagnostyczny? Opis przypadku [Lyme carditis—A bitter lesson or a delayed diagnostic success—A case report]. *Kardiol. Pol.* 2007, 65, 1228–1230. (In Polish) [PubMed]
- Schwartz, A.M.; Hinckley, A.F.; Mead, P.S.; Hook, S.A.; Kugeler, K.J. Surveillance for lyme disease—United States, 2008–2015. MMWR Surveill. Summ. 2017, 66, 1–12. [CrossRef] [PubMed]
- 86. Uzomah, U.A.; Rozen, G.; Hosseini, S.M.; Shaqdan, A.; Ledesma, P.A.; Yu, X.; Khaloo, P.; Galvin, J.; Ptaszek, L.M.; Ruskin, J.N. Incidence of carditis and predictors of pacemaker implantation in patients hospitalized with Lyme disease. *PLoS ONE* **2021**, *16*, e0259123. [CrossRef]
- Strle, F.; Wormser, G.P.; Mead, P.; Dhaduvai, K.; Longo, M.V.; Adenikinju, O.; Soman, S.; Tefera, Y.; Maraspin, V.; Lotrič-Furlan, S.; et al. Gender disparity between cutaneous and non-cutaneous manifestations of Lyme borreliosis. *PLoS ONE* 2013, *8*, e64110. [CrossRef] [PubMed]
- 88. Kugeler, K.J.; Mead, P.S.; Schwartz, A.M.; Hinckley, A.F. Changing Trends in Age and Sex Distributions of Lyme Disease-United States, 1992–2016. *Public Health Rep.* 2022, 137, 655–659. [CrossRef] [PubMed]
- 89. Bennet, L.; Stjernberg, L.; Berglund, J. Effect of gender on clinical and epidemiologic features of Lyme borreliosis. *Vector Borne Zoonotic Dis.* **2007**, *7*, 34–41. [CrossRef]
- 90. Moon, K.A.; Pollak, J.S.; Poulsen, M.N.; Heaney, C.D.; Hirsch, A.G.; Schwartz, B.S. Risk factors for Lyme disease stage and manifestation using electronic health records. *BMC Infect. Dis.* **2021**, *21*, 1269. [CrossRef]
- 91. Radesich, C.; Del Mestre, E.; Medo, K.; Vitrella, G.; Manca, P.; Chiatto, M.; Castrichini, M.; Sinagra, G. Lyme Carditis: From Pathophysiology to Clinical Management. *Pathogens* **2022**, *11*, 582. [CrossRef]
- 92. Brown, E.L.; Wooten, R.M.; Johnson, B.J.; Iozzo, R.V.; Smith, A.; Dolan, M.C.; Guo, B.P.; Weis, J.J.; Höök, M. Resistance to Lyme disease in decorin-deficient mice. *J. Clin. Investig.* 2001, 107, 845–852. [CrossRef]
- Caine, J.A.; Coburn, J. A short-term Borrelia burgdorferi infection model identifies tissue tropisms and bloodstream survival conferred by adhesion proteins. *Infect. Immun.* 2015, *83*, 3184–3194. [CrossRef] [PubMed]
- Liu, S.; Yuan, S.; Kongstad, O.; Olsson, S.B. Gender differences in the electrophysiological characteristics of atrioventricular conduction system and their clinical implications. *Scand. Cardiovasc. J.* 2001, 35, 313–317. [CrossRef] [PubMed]
- Shan, R.; Ning, Y.; Ma, Y.; Liu, S.; Wu, J.; Fan, X.; Lv, J.; Wang, B.; Li, S.; Li, L. Prevalence and risk factors of atrioventricular block among 15 million Chinese health examination participants in 2018: A nation-wide cross-sectional study. *BMC Cardiovasc. Disord.* 2021, 21, 289. [CrossRef]
- Cheng, S.; Keyes, M.J.; Larson, M.G.; McCabe, E.L.; Newton-Cheh, C.; Levy, D.; Benjamin, E.J.; Vasan, R.S.; Wang, T.J. Long-term outcomes in individuals with prolonged PR interval or first-degree atrioventricular block. *JAMA* 2009, 301, 2571–2577. [CrossRef] [PubMed]
- 97. National Guideline Centre (UK). Evidence Review for the Management of Lyme Carditis: Lyme Disease: Diagnosis and Management: Evidence Review I. London: National Institute for Health and Care Excellence (NICE); 2018 Apr. (NICE Guideline, No. 95.). Available online: https://www.ncbi.nlm.nih.gov/books/NBK578170/ (accessed on 9 March 2024).
- 98. Wamboldt, R.; Wang, C.N.; Miller, J.C.; Enriquez, A.; Yeung, C.; Chacko, S.; Foisy, M.; Baranchuk, A. Pacemaker Explantation in Patients with Lyme Carditis. *JACC Case Rep.* 2022, *4*, 613–616. [CrossRef]

- 99. Lelovas, P.; Dontas, I.; Bassiakou, E.; Xanthos, T. Cardiac implications of Lyme disease, diagnosis and therapeutic approach. *Int. J. Cardiol.* **2008**, *129*, 15–21. [CrossRef]
- 100. Ehdaie, A.; Cingolani, E.; Shehata, M.; Wang, X.; Curtis, A.B.; Chugh, S.S. Sex Differences in Cardiac Arrhythmias: Clinical and Research Implications. *Circ. Arrhythmia Electrophysiol.* **2018**, *11*, e005680. [CrossRef]

**Disclaimer/Publisher's Note:** The statements, opinions and data contained in all publications are solely those of the individual author(s) and contributor(s) and not of MDPI and/or the editor(s). MDPI and/or the editor(s) disclaim responsibility for any injury to people or property resulting from any ideas, methods, instructions or products referred to in the content.