

SUPPLEMENTAL MATERIALS

The rise in tubular pH during hypercalciuria exacerbates calcium stone formation

Farai Gombedza ¹, Samuel Shin ^{1,2}, Jaclyn Sadiua ¹, George B. Stackhouse ³ and Bidhan C. Bandyopadhyay ^{1,2,4*}

¹ Calcium Signaling Laboratory, Research Service, Veterans Affairs Medical Center, 50 Irving Street, NW, Washington, DC 20422, USA

² Department of Biomedical Engineering, The Catholic University of America, 620 Michigan Avenue NE, Washington DC, 20064, USA.

³ Urology Service, Veterans Affairs Medical Center, 50 Irving Street, NW, Washington, DC 20422, USA

⁴ Division of Renal Diseases & Hypertension, Department of Medicine, The George Washington University, Washington DC, 20037, USA

Running title: Rise in tubular Ca²⁺ and pH induces Calcium Nephrolithiasis

Keywords: hypercalciuria; renal tubular pH; proximal tubule; oxidative stress; inflammation; fibrosis; apoptosis; calcium nephrolithiasis

***Corresponding author:** Bidhan C. Bandyopadhyay, PhD. Chief, Calcium Signaling Laboratory, 151 Research Service, Veterans Affairs Medical Center, 50 Irving Street, NW, Washington, DC 20422, Phone: (202) 745-8622, Fax: (202) 462-2006; E-mail: bidhan.bandyopadhyay@va.gov

Supplemental Figure

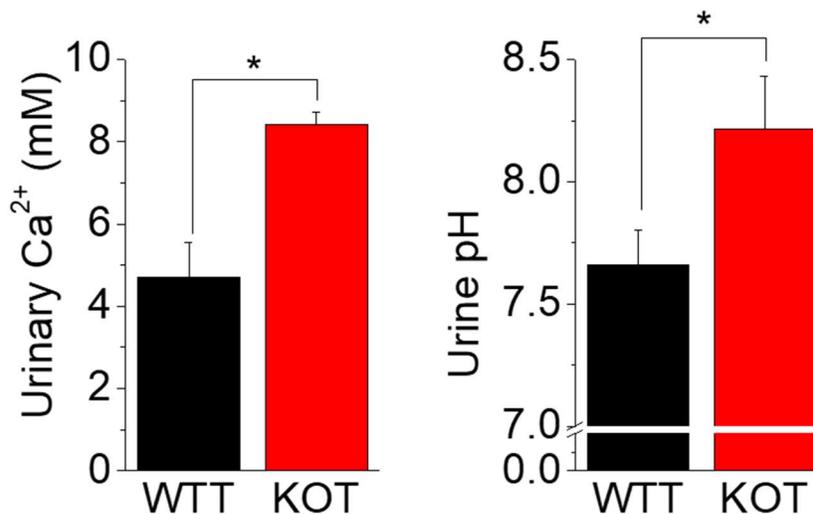

Figure S1. Urinary Ca²⁺ and pH measurements of mice following 2% calcium gluconate plus 0.08% acetazolamide treatments. Bar diagrams show significant changes between the treated group (WTT and KOT). Representative bar graphs are plotted from means \pm SEM of 4 separate experiments. *, $p < 0.05$.