

Short Note

Is there Emergence of Clinical HBV Resistance Under Long-Term HBV Combination Therapy? A Challenging Case Report

Knud Schewe¹, Christian Noah², Hüseyin Sirma³, Stefan Schmiedel⁴, Jan van Lunzen⁴, Jürgen Kurt Rockstroh⁵, and Oliver Schildgen^{5,6,*}

- ¹ Infektionsmedizinisches Centrum Hamburg (ICH St. Georg), Germany; E-Mail: schewe@ich-hamburg.de
- ² IPM Biotech GmbH, Labor Lademannbogen, Hamburg, Germany;
 E-Mail: christian.noah@labor-lademannbogen.de
- ³ Heinrich-Pette-Institute, Hamburg, Germany; E-Mail: sirhus@rocketmail.com
- ⁴ University Hospital Eppendorf (UKE), Hamburg, Germany; E-Mails: stefan.schmiedel@uke-hh.de (S.S.); v.lunzen@uke.uni-hamburg.de (J.v.L.)
- ⁵ University Hospital Bonn, Germany; E-Mail: Juergen.Rockstroh@ukb.uni-bonn.de
- ⁶ Kliniken der Stadt Köln gGmbH, Cologne, Germany
- * Author to whom correspondence should be addressed: E-Mail: schildgeno@kliniken-koeln.de; Tel.: +49-221-8907-13467; Fax: +49-221-8907-3542.

Received: 24 June 2010; in revised form: 16 July 2010 / Accepted: 28 July 2010 / Published: 29 July 2010

Abstract: A first case of clinical tenofovir (TDF) HBV resistance in an HIV/HBV coinfected patient who developed an acute flare of hepatitis B is reported. The clinical course was accompanied by signs of acute liver failure after being on successful HBV treatment with tenofovir and persistently undetectable HBV-DNA viral load for over five years.

Keywords: HIV-HBV-coinfection; tenofovir; clinical HBV resistance

Case Report

1565

We report the case of a 44-year-old HIV/HBV co-infected homosexual patient who was on HBV treatment with tenofovir for over five years with HBV virus load below the detection limit. In August 2008 he developed an acute flare of hepatitis B with signs of acute liver failure. All subsequent procedures described below were performed after written informed consent and in accordance with a positive vote by the local ethical committees.

Chronic HBeAg-positive HBV-infection was diagnosed in 1995. He was treated with non-modified interferon ($5x10^7$ U; 3x/week) for 12 months, without any response. In 1997 HIV infection was diagnosed with a CD4 Nadir of 280/µl. Antiretroviral therapy (ART) was initiated in 1997 combining zidovudine (AZT), lamivudine (3TC) and indinavir (IDV). In October 1999 the patient was referred to our clinic.

Determination of HBV-DNA load revealed approximately >6xlog10 genome equivalents and an HIV load of 4xlog10 copies/ml, with the GPT/ALT being 45 U/L and CD4 600/µl. HBV sequence analysis was not performed at that time. Genotypic HIV sequencing revealed the rt-mutations M184V, L214F, L90M. HIV therapy was subsequently switched to abacavir (ABC), didanosine (DDI), stavudine (d4T) and 3TC leading to a drop of HIV titer below 50 copies/ml.

An acute toxic hepatitis (Figure 1) due to abuse of anabolic steroids necessitated an interruption of ART in 06/2001 and resulted in an increase of HIV viral load (Figure 2). In 09/2002 ART was resumed with the combination of tenofovir, DDI, ABC and efavirenz (EFV). During the next years, HBV-titer declined below the detection level (04/2003: <1000 copies/ml; 10/2003: 8000c/ml; 02/2004: 4000c/ml; 08/2004: 5000c/ml; 04/2005: 1000c/ml; 10/2005: <100c/ml; 11/2006: <70c/ml; 03/2007: <70c/ml).

In 2004 hypertension was diagnosed and treated with ramipril and hydrochlorothiazide. Acute myocardial infarction with cardiac arrest and emergency stenting of the left main coronary artery occurred in January 2008. Coronary artery disease and cardiac insufficiency with an ejection fraction of 25% was treated with clopidogrel, acetyl salicylic acid (ASS), carvedilol, ramipril, torasemid and simvastatin. In response to the publication of D:A:D cohort data showing an increased risk of myocardial infarction in patients treated with DDI and ABC, the latter drugs were discontinued in June 2008 and the ART regimen was switched to Emtricitabine (FTC), AZT, TDF and EFV [1]. The patient did not show up for scheduled laboratory examinations in 07/2008. In 08/2008 clinically severe acute hepatitis with signs of liver failure developed (ALT 3.060 U/l, AST 3004 U/l, AP 189 U/l, Bilirubin 24 mg/dl, INR 1,59, and (Pseudo-)Cholinesterase/CHE 4060 U/l). At this time HBV-load increased to 200.000 IU/ml (approx. 1×10^7 c/mL). Abuse of illicit drugs, herbal medications or anabolic steroids was not recorded. Autoimmune hepatitis, Wilson's disease, Hemochromatosis, acute viral hepatitis A/C/D/E were excluded by laboratory examinations. The patient was admitted to the hospital for impending liver failure. Liver biopsy revealed expanded lymphocytic portal-lobular inflammation with necrosis and apoptotic areas, multifocal border zone activity, portal fibrosis and 30% fatty parenchyma that was suspected to have a toxic component. Concerns of possible drug toxicity led to the discontinuation of simvastatin, clopidogrel, and FTC. Meanwhile Entecavir was added to the regimen and led to a rapid decline of HBV viremia, improvement of liver function tests and clinical symptoms (Figure 1). HBV-DNA became undetectable in 01/2009 and transaminases returned to normal levels in 05/2009. Analysis of stored frozen plasma samples revealed HBV titer of 9.800.000 U/ml in 08/2007, 20.000 U/ml in 11/2007 and 4.200 U/ml in 05/2008. In 11/2007 serum transaminases were elevated for the first time since 04/2005 (ALT: 80 U/l, AST: 53 U/l).

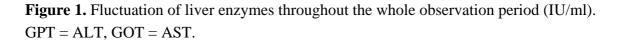

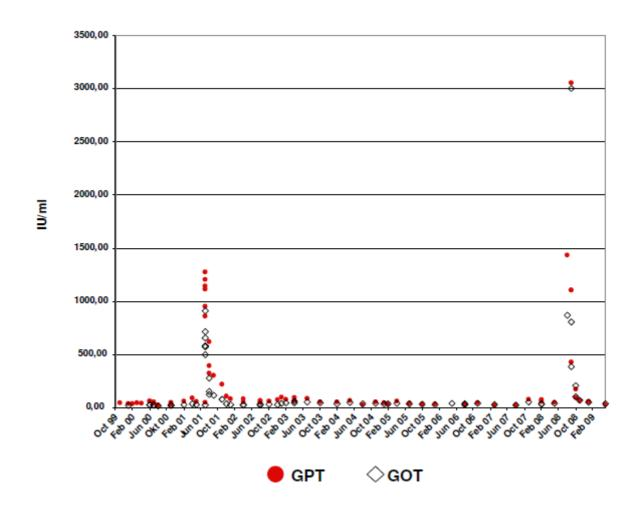

At the time of the flare in 08/2008 sequencing of the HBV polymerase was performed in three independent laboratories with identical results. The patient is infected with an HBV genotype A (99.8% similarity). Although the patient was continuously treated with TDF+FTC, no mutations known or suspected to contribute to TDF/3TC/FTC resistance were found except polymorphisms rtL217R and rtS219A. However, none of them are mediating or associated with TDF resistance [2,3,4].

Despite the lack of mutations leading to tenofovir (TDF) resistance, the patient suffered from clinical resistance to anti-HBV therapy. HBV DNA levels fluctuated strongly despite continuous treatment with TDF over one year with minimal increases in transaminases (1-2 times the upper limit of normal). Analysis of 165 HIV/HBV-coinfected patients in France showed that clinical resistance to tenofovir occurred only in two cases, both of them infected with HBV genotype A [5]. Here, previously undescribed R274W and S219A mutations were found, but no A194T mutation was detected. As a matter of speculation, however, those mutations or hitherto un-observed mutations

located in the periphery of the putative active domain of the viral reverse transcriptase may be

responsible for the virological breakthrough, highlighting the need for systematic analyses of the whole viral polymerase gene in case of resistance [1-17]. As long as no crystal structure of the molecule exists computer assisted models may be a good approximation in the prediction of the resistance profile when a given mutation occurs.

Figure 2. Course of viremia of both HIV-RNA and HBV-DNA (genome copies per ml plasma) throughout the observation period. 3TC: Lamivudine; TI: Treatment Interruption; TDF: Tenofovir; FTC: Emtricitabine; ETV: Entecavir.

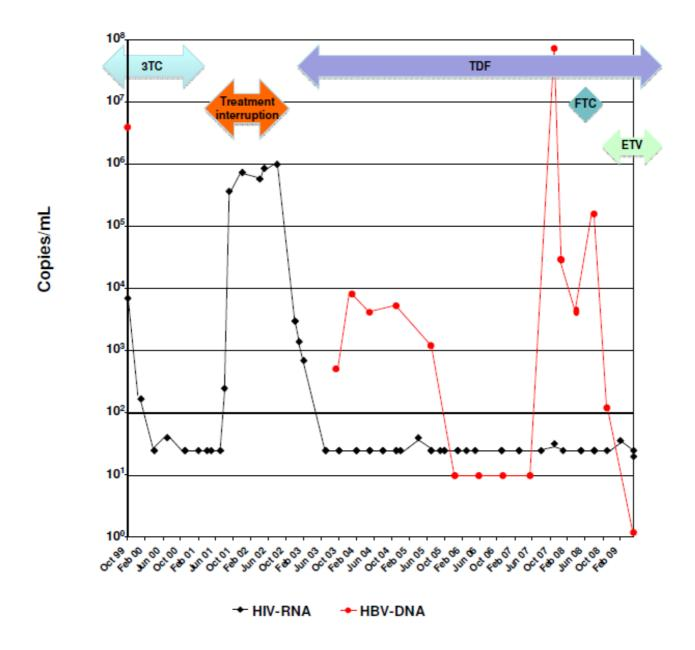

The HIV load during the HBV flare remained below 50 copies/ml, thus clearly proving the patients' adherence to antiviral therapy particularly accounting for the low genetic barrier of an efavirenz based antiretroviral regimen. Nevertheless, although general lack of treatment adherence is most unlikely in

view of HIV viremia remaining suppressed, it cannot be fully ruled out that the patient was not fully adherent to TDF. In this context extremely high HBV load of 9.800.000 U/ml in 08/2007 is intriguing and a measurement of the TDF drugs levels should have occurred to fully exclude any lack of compliance. Since some rt217R variant HBV-strains remain susceptible to antiviral therapy, it is rather unlikely that this mutation alone accounts for the observed clinical resistance. It appears likely that resistance to antiviral therapy in HBV infected patients is due to – so far unknown - host mechanisms [17]. In conjunction with pre-existing liver damage components of the complex antiretroviral and cardiovascular drug regimen may have contributed to liver dysfunction which in turn led to the clinical picture of acute liver failure in our patient.

Acknowledgements

This work was partially supported by a grant from the DFG and German Ministry for Education and Research (BMBF) (HOPE-Project).

Ethics Statement

This clinical case was conducted according to the principles expressed in the Declaration of Helsinki. The medical interventions were approved by the Institutional Review Board of University of Bonn. The patient provided written informed consent for the collection of samples and subsequent analysis.

Financial Disclosure

Christian Noah is employed by IPM Biotech GmbH which is a commercial organization. However, IPM Biotech GmbH has no commercial interest in this study nor has spent any funds in the present study. Oliver Schildgen is employed by the Kliniken der Stadt Köln gGmbH which is a non-commercial organization.

References and Notes

- D:A:D Study Group; Sabin, C.A.; Worm, S.W.; Weber, R.; Reiss, P.; El-Sadr, W.; Dabis, F.; De Wit, S.; Law, M.; D'Arminio, M.A.; Friis-Møller, N.; Kirk, O.; Pradier, C.; Weller, I.; Phillips, A.N.; Lundgren, J.D.; *et al.* Use of nucleoside reverse transcriptase inhibitors and risk of myocardial infarction in HIV-infected patients enrolled in the D:A:D study: a multi-cohort collaboration. *Lancet* 2008, *371*, 1417-1426.
- Audsley, J.; Arrifin, N.; Yuen, L.K.; Ayres, A.; Crowe, S.M.; Bartholomeusz, A.; Locarnini, S.A.; Mijch, A.; Lewin, S.R.; Sasadeusz, J. Prolonged use of tenofovir in HIV/hepatitis B virus (HBV)coinfected individuals does not lead to HBV polymerase mutations and is associated with persistence of lamivudine HBV polymerase mutations. *HIV Med.* 2009, *10*, 229-235.
- 3. Ghany, M.G.; Doo, E.C. Antiviral resistance and hepatitis B therapy. *Hepatology* **2009**, *49* (Suppl. 5), S174-184.

- 4. Pastor, R.; Habersetzer, F.; Fafi-Kremer, S.; Doffoel, M.; Baumert, T.F.; Gut, J.P.; Stoll-Keller, F.; Schvoerer, E. Hepatitis B virus mutations potentially conferring adefovir/tenofovir resistance in treatment-naive patients. *World J. Gastroenterol.* **2009**, *15*, 753-755.
- 5. Lacombe, K.G.; Boyd, J; Bonnard, A. *HBV blippers and rebounders under treatment with tenofovir in HIV/HBV co-infection*. 16th Conference on retroviruses and opportunistic infections. Montreal, Canada, 2009.
- Boyd, A.; Lacombe, K.; Miailhes, P.; Gozlan, J.; Bonnard, P.; Molina, J.M.; Lascoux-Combe, C.; Serfaty, L.; Gault, E.; Desvarieux, M.; Girard, P.M. Longitudinal evaluation of viral interactions in treated HIV-hepatitis B co-infected patients with additional hepatitis C and D virus. *J. Viral Hepatitis* 2010, *17*, 65-76.
- Lacombe, K.; Gozlan, J.; Boyd, A.; Boelle, P.Y.; Bonnard, P.; Molina, J.M.; Miailhes, P.; Lascoux-Combe, C.; Serfaty, L.; Zoulim, F.; Girard, P.M. Comparison of the antiviral activity of adefovir and tenofovir on hepatitis B virus in HIV-HBV-coinfected patients. *Antivir Ther.* 2008, 13, 705-713.
- Matthews, G.V.; Avihingsanon, A.; Lewin, S.R.; Amin, J.; Rerknimitr, R.; Petcharapirat, P.; Marks, P.; Sasadeusz, J.; Cooper, D.A.; Bowden, S.; Locarnini, S.; Ruxrungtham, K.; Dore, G.J. A randomized trial of combination hepatitis B therapy in HIV/HBV coinfected antiretroviral naive individuals in Thailand. *Hepatology* 2008, *48*, 1062-1069.
- 9. Hann, H.W.; Chae, H.B.; Dunn, S.R. Tenofovir (TDF) has stronger antiviral effect than adefovir (ADV) against lamivudine (LAM)-resistant hepatitis B virus (HBV). *Hepatol Int.* **2008**, *2*, 244-249.
- Tan, J.; Degertekin, B.; Wong, S.N.; Husain, M.; Oberhelman, K.; Lok, A.S. Tenofovir monotherapy is effective in hepatitis B patients with antiviral treatment failure to adefovir in the absence of adefovir-resistant mutations. *J. Hepatol.* 2008, 48, 391-398.
- 11. Shim, J.H.; Suh, D.J.; Kim, K.M.; Lim, Y.S.; Lee, H.C.; Chung, Y.H.; Lee, Y.S. Efficacy of entecavir in patients with chronic hepatitis B resistant to both lamivudine and adefovir or to lamivudine alone. *Hepatology* **2009**, *50*, 1064-1071.
- 12. Chen, J.; Han, J.H.; Liu, C.; Yu, R.H.; Li, F.Z; Li, Q.F.; Gong, G.Z. Short-term entecavir therapy of chronic severe hepatitis B. *Hepatobiliary Pancreat Dis Int.* **2009**, *8*, 261-266.
- Chang, T.T.; Chao, Y.C.; Gorbakov, V.V.; Han, K.H.; Gish, R.G.; de Man, R.; Cheinquer, H.; Bessone, F.; Brett-Smith, H.; Tamez, R. Results of up to 2 years of entecavir vs lamivudine therapy in nucleoside-naive HBeAg-positive patients with chronic hepatitis B. J. Viral Hepatitis 2009, 16, 784-789.
- Tenney, D.J.; Rose, R.E.; Baldick, C.J.; Pokornowski, K.A.; Eggers, B.J.; Fang, J.; Wichroski, M.J.; Xu, D.; Yang, J.; Wilber, R.B.; Colonno, R.J. Long-term monitoring shows hepatitis B virus resistance to entecavir in nucleoside-naive patients is rare through 5 years of therapy. *Hepatology* 2009, 49, 1503-1514.
- Sherman, M.; Yurdaydin, C.; Simsek, H.; Silva, M.; Liaw, Y.F.; Rustgi, V.K.; Sette, H.; Tsai, N.; Tenney, D.J.; Vaughan, J.; Kreter, B.; Hindes, R. AI463026 Benefits of Entecavir for Hepatitis B Liver Disease (BEHoLD) Study Group *et al.* Entecavir therapy for lamivudine-refractory chronic hepatitis B: improved virologic; biochemical; and serology outcomes through 96 weeks. *Hepatology* 2008, 48, 99-108.

- Schildgen, O.; Schewe, C.K.; Vogel, M.; Däumer, M.; Kaiser, R.; Weitner, L.; Matz, B.; Rockstroh, J.K. Successful therapy of hepatitis B with tenofovir in HIV-infected patients failing previous adefovir and lamivudine treatment. *Aids* 2004, *18*, 2325-2327.
- Schildgen, O.; Sirma, H.; Funk, A.; Olotu, C.; Wend, U.C.; Hartmann, H.; Helm, M.; Rockstroh, J.K.; Willems, W.R.; Will, H.; Gerlich, W.H. Variant of hepatitis B virus with primary resistance to adefovir. *N. Engl. J. Med.* 2006, *354*, 1807-1812.

© 2010 by the authors; licensee MDPI, Basel, Switzerland. This article is an Open Access article distributed under the terms and conditions of the Creative Commons Attribution license (http://creativecommons.org/licenses/by/3.0/).