



# Communication Relationship between Spinal Alignment and Glenohumeral Joint Elevation in Kyphotic Elderly Women

Manami Yamamoto <sup>1,\*,†</sup>, Yumi Kubo <sup>1,†</sup> and Kotaro Yamakado <sup>2,†</sup>

- <sup>1</sup> Department of Rehabilitation, Fukui General Hospital Clinic, Fukui 910-0067, Japan; pt-yuu7\_sogo913@ypost.plala.or.jp
- <sup>2</sup> Department of Orthopaedic Surgery, Fukui General Hospital, Fukui 910-8561, Japan; yamakadok@gmail.com
- \* Correspondence: strawberry3poor@yahoo.co.jp; Tel.: +81-776-591-300; Fax: +81-776-592-538
- + These authors contributed equally to this work.

## Academic Editor: Giuseppe Musumeci Received: 19 August 2016; Accepted: 19 October 2016; Published: 1 November 2016

**Abstract:** The purpose of this study was to evaluate the relationship between spine alignment and shoulder elevation in a kyphotic elderly population. Twenty-three consecutive female patients who underwent balloon kyphoplasty for spinal compression fractures without shoulder symptoms were examined (mean age,  $76 \pm 6.3$  years). Thoracic kyphosis angle (TK), lumbar lordosis angle (LL), and pelvic tilt angle (PT) were measured on standing true lateral radiographs of the whole spine. The shoulder active range of motion with or without scapular fixation was measured in the sitting position. The University of California Los Angeles (UCLA) Shoulder Score was recorded as the functional evaluation. The total elevation angle was  $128.9^{\circ} \pm 22^{\circ}$ , the glenohumeral angle was  $80.7^{\circ} \pm 10.9^{\circ}$ , and the UCLA Shoulder Score was  $32.4 \pm 2.1$ . The TK was  $36.7^{\circ}$ , the LL was  $-29.1^{\circ}$ , and the PT was  $30.5^{\circ}$ . The total elevation angle was significantly negatively correlated with LL. TK and PT were not significantly correlated with any parameter. The total shoulder elevation angle was limited in the kyphotic elderly women in this study, and kyphotic change appeared to interfere with spinal extension and reduced the total elevation arc with no glenohumeral motion deficit. A reduction in total shoulder elevation was negatively correlated with LL.

Keywords: kyphosis; elderly; range of motion; shoulder

## 1. Introduction

Kyphotic spinal deformities are common among the elderly [1]. A reduction in the lumbar lordosis angle (LL) and pelvic tilt angle (PT) are also characteristic of aging. Kyphosis is considered age-related and is well tolerated in the majority of the population; however, it reduces spinal extension [2–4]. Shoulder elevation is accompanied by spinal extension. In the clinical situation, limitation of the shoulder elevation in the kyphotic elderly person is common; however, little has been reported on the relationship between spine alignment and shoulder elevation, particularly in the elderly. The purpose of this study was to clarify the relationship between spine alignment and shoulder elevation in a kyphotic elderly population.

# 2. Materials and Methods

We recruited 23 consecutive female patients (mean age,  $76 \pm 6.3$  years; height,  $149.3 \pm 6.7$  cm; weight,  $48.1 \pm 10.4$  kg) who underwent balloon kyphoplasty for spinal compression fractures at our

institute (Table 1). Patients with shoulder complaints or a history of shoulder surgery or trauma were excluded.

Characteristic	$\textbf{Mean} \pm \textbf{SD}$
Age (years) Height (cm) Weight (kg)	$76 \pm 6.3 \\ 149.3 \pm 6.7 \\ 48.1 \pm 10.4$

Table 1. Patient characteristics.

Spine alignment was evaluated on standing true lateral radiographs of the whole spine. The thoracic kyphosis angle (TK), LL, and PT were measured for each subject (Figures 1 and 2). The TK was defined as the angle between the superior endplate of T1 and the inferior endplate of T12. LL was the angle between the inferior endplate of T12 and the superior endplate of S1. PT was the angle between the line connecting the midpoint of the superior endplate of S1 with the center of the femoral head and the vertical line.

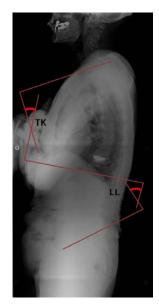

**Figure 1.** Method of measuring spinal alignment. Thoracic kyphosis angle (TK) is measured from the superior endplate of T1 to the inferior endplate of T12; Lumbar lordosis angle (LL) is measured from the inferior endplate of T12 to the superior endplate of S1.

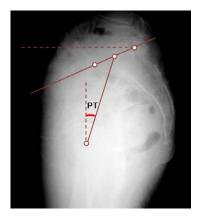

**Figure 2.** Method of measuring pelvic alignment. Pelvic tilt angle (PT) is measured as the line drawn from the center of the superior endplate of S1 to the femoral head.

The shoulder active range of motion was measured in the sitting position. Elevation was measured in two ways: without scapular fixation (combined motion of the scapulothoracic and glenohumeral (GH) joint, total elevation angle) and with the scapula fixed (GH joint motion, GH angle). The University of California Los Angeles (UCLA) Shoulder Score was recorded as the functional evaluation. Recorded values of TK, LL, and PT were compared with reported reference values.

Statistical analyses were performed with Pearson correlations with significance set at p < 0.05.

### 3. Results

The average total elevation angle was  $128.9^{\circ} \pm 22^{\circ}$ , the GH angle was  $80.7^{\circ} \pm 10.9^{\circ}$ , and the UCLA Score was  $32.4 \pm 2.1$ . The TK was  $36.7^{\circ}$ , the LL was  $-29.1^{\circ}$ , and the PT was  $30.5^{\circ}$  (Tables 2 and 3). Compared with the reported reference values [5], TK was within the normal range and LL and PT were slightly larger, showing lumbar lordosis and decreased pelvic tilt. The total elevation angle was significantly negatively correlated with LL (Table 4). TK and PT were not significantly correlated with any parameters.

Table 2. Shoulder elevation angle and clinical result.

Parameter	Mean (Range)
Combined angle	128.9° (75°-170°)
GH angle	80.7° (65°-100°)
UCLA Shoulder Score	32.4 (28–35)

GH, glenohumeral; UCLA, University of California Los Angeles; Total elevation angle is the shoulder elevation with no scapula fixation; the GH angle is shoulder elevation with scapula fixation.

Angle	Measured Value Mean (SD)	Normal Values in Japanese Population (Range) [5]
TK	36.7° (SD, 14.1°)	$17.0^{\circ}$ – $64.0^{\circ}$
LL	−29.2° (SD, 17°)	-32.9°73.3°
PT	30.5° (SD, 11.4°)	$0^\circ$ – $6.1^\circ$

Table 3. Spinal alignment.

TK, thoracic kyphosis angle; LL, lumbar lordosis angle; PT, pelvic tilt angle.

TT 1 1 4	0 1 1			• 1	1 1	
Table 4	( orrelation	coefficient r	hetween	sninal	alignment angle	29
Iubic 1.	Conclution	coefficient c		opniai	angiment angi	<u> </u>

Angle	r Value	<i>p</i> Value
Combined angle		
TK	0.011	0.961
LL	-0.564	0.005
PT	-0.195	0.373
GH angle		
TK	0.018	0.934
LL	0.019	0.930
PT	0.086	0.697
UCLA Shoulder Score		
TK	-0.148	0.500
LL	-0.354	0.097
PT	-0.055	0.830

TK, thoracic kyphosis angle; LL, lumbar lordosis angle; PT, pelvic tilt angle; GH, glenohumeral; UCLA, University of California Los Angeles.

#### 4. Discussion

The total shoulder elevation angle was limited in the kyphotic elderly women in the current study. This study also showed that the GH angle was maintained, indicating that kyphotic changes may interfere with spinal extension and reduce the total elevation arc without GH motion deficit [2–4]. Kapandji reported that spinal extension accompanied shoulder elevation when the angle exceeded 120° [2]. At the final stage of the elevation, spinal extension enhances lumbar lordosis. This lumbar lordotic motion reportedly contributes to shoulder elevation. Drzał-Grabiec and colleagues evaluated parameters characterizing the posture of women over the age of 60 years compared with a control group to determine the dynamics of body posture changes in the following decades [1]. They found that thoracic kyphosis depth significantly deepened with age and there were statistically significant differences in the thoracic-lumbar spine slope and upper thoracic spine slope while the lumbar spine slope did not show significant differences between age groups.

In this study, given the significant negative correlation between the shoulder elevation angle and LL, it seemed that the decreased lumbar lordosis angle restricted total shoulder elevation. Imagama and colleagues reported that increased thoracic kyphosis, increased spinal inclination and weak back muscle strength are the risk factors for limited shoulder ROM [6]. Theoretically, thoracic kyphosis, which reduces scapular upward rotation, could lead to decreased shoulder elevation: however, we found no statistically significant correlation between TK/PT and shoulder elevation. Pelvic tilt was also not associated with shoulder elevation. However, a reduction of LL was thought to compensate for the increased TK, and advancement of the kyphotic angle was thought to indirectly decrease shoulder elevation.

The current study suggested that women aged over 60 years have a greater risk of ROM restriction and lesser postoperative scores. The mean UCLA Shoulder Score in kyphotic elderly patients without shoulder symptoms was approximately 32 in this study. Because of recent advances in shoulder surgery and anesthesia, shoulder arthroplasty or reconstruction surgery in the elderly population is increasing [7–9]. The UCLA Shoulder Score does not have an age-adjusted equation, as seen in the Constant-Murray score [10–12]. The expected maximum score would be approximately 32 (which is ordinarily rated "good"), and the maximum expected elevation angle would be 130° for the kyphotic elderly population.

There are several limitations of our study. The subjects were limited to women, all of whom underwent vertebroplasty although they had no shoulder symptoms. Spinal alignments were examined in the static setting and thus did not account for dynamic vertebral mobility. Further study (such as motion capture analysis) is necessary.

#### 5. Conclusions

The total shoulder elevation angle and clinical score were limited in kyphotic elderly women. The average total elevation angle was 129° and the UCLA Score was 32.4. Kyphotic changes seemed to interfere with spinal extension and reduced the total elevation arc without GH motion deficit. A reduction in total shoulder elevation was negatively correlated with LL.

**Author Contributions:** Manami Yamamoto and Yumi Kubo conducted the acquisition of data. Manami Yamamoto, Yumi Kubo and Kotaro Yamakado were drafting of manuscript and wrote the main paper. All authors discussed the study conception and design, the results and implications at all stages.

Conflicts of Interest: The authors declare no conflict of interest.

#### References

- 1. Drzał-Grabiec, J.; Snela, S.; Rykała, J.; Podgórska, J.; Banaś, A. Changes in the body posture of women occurring with age. *BMC Geriatr.* **2013**, *13*, 108. [CrossRef] [PubMed]
- 2. Kapandji, I.A. The Physiology of the Joints: Upper Limb; Churchill Livingstone: London, UK, 2007.
- 3. Crawford, H.J.; Jull, G.A. The influence of thoracic posture and movement on range of arm elevation. *Physiother. Theory Pract.* **1993**, *9*, 143–148. [CrossRef]
- 4. Stewart, S.G.; Jull, G.A.; Ng, J.K.-F.; Willems, J.M. An initial analysis of thoracic spine movement during unilateral arm elevation. *J. Man. Manip. Ther.* **1995**, *3*, 15–20. [CrossRef]

- 5. Kanemura, T.; Satake, K.; Yamaguchi, H. Sagittal spino-pelvic alignment in an asymptomatic Japanese population. *Seisaigai* **2013**, *56*, 805–814. (In Japanese)
- 6. Imagama, S.; Hasegaw, Y.; Wakao, N.; Hirano, K.; Muramoto, A.; Ishiguro, N. Impact of spinal alignment and back muscle strength on shoulder range of motion in middle-aged and elderly people in a prospective cohort study. *Eur. Spine J.* **2014**, *23*, 1414–1419. [CrossRef] [PubMed]
- Kaisidis, A.; Pantos, P.G.; Heger, H.; Bochlos, D.; Selimas, S.; Oikonomoulas, V. Reverse shoulder arthroplasty for the treatment of three and four part fractures of the proximal humerus in patients older than 75 years old. *Acta Orthop. Belg.* 2014, *80*, 99–105. [PubMed]
- Churchill, R.S. Elective shoulder arthroplasty in patients older than ninety years of age. *J. Shoulder Elbow Surg.* 2008, 17, 376–379. [CrossRef] [PubMed]
- 9. Ricchetti, E.T.; Abboud, J.A.; Kuntz, A.F.; Ramsey, M.L.; Glaser, D.L.; Williams, G.R. Total shoulder arthroplasty in older patients: Increased perioperative morbidity? *Clin. Orthop. Relat. Res.* 2011, 469, 1042–1049. [CrossRef] [PubMed]
- 10. Amstutz, H.C.; Sew Hoy, A.L.; Clarke, I.C. UCLA anatomic total shoulder arthroplasty. *Clin. Orthop. Relat. Res.* **1981**, 155, 7–20. [CrossRef]
- 11. Nutton, R.W.; McBirnie, J.M.; Phillips, C. Treatment of chronic rotator-cuff impingement by arthroscopic subacromial decompression. *J. Bone Jt. Surg.* **1997**, *79*, 73–76. [CrossRef]
- 12. Constant, C.R.; Murley, A.H. A clinical method of functional assessment of the shoulder. *Clin. Orthop. Relat. Res.* **1987**, 214, 160–164. [CrossRef]



© 2016 by the authors; licensee MDPI, Basel, Switzerland. This article is an open access article distributed under the terms and conditions of the Creative Commons Attribution (CC-BY) license (http://creativecommons.org/licenses/by/4.0/).