



Correction

Correction: Warzecha, Z., et al. Therapeutic Effect of Low Doses of Acenocoumarol in the Course of Ischemia/Reperfusion-Induced Acute Pancreatitis in Rats. *Int. J. Mol. Sci.* 2017, 18, 882

Zygmunt Warzecha ¹, Paweł Sendur ², Piotr Ceranowicz ^{1,*}  , Jakub Cieszkowski ¹, Marcin Dembiński ³, Ryszard Sendur ¹, Joanna Bonior ⁴, Jolanta Jaworek ⁴, Tadeusz Ambroży ⁵, Rafał Olszanecki ⁶, Beata Kuśnierz-Cabala ⁷, Kaczmazzyk Tomasz ⁸, Romana Tomaszewska ⁹ and Artur Dembiński ¹

- ¹ Department of Physiology, Faculty of Medicine, Jagiellonian University Medical College, 16 Grzegorzewska St., 31-531 Cracow, Poland; mpwarzec@cyf-kr.edu.pl (Z.W.); jakub.cieszkowski@uj.edu.pl (J.C.); ryszard.sendur@uj.edu.pl (R.S.); mpdembin@cyf-kr.edu.pl (A.D.)
- ² The University Hospital in Cracow, 31-531 Cracow, Poland; p.send@interia.pl
- ³ Second Department of General Surgery, Faculty of Medicine, Jagiellonian University Medical College, 31-531 Cracow, Poland; mpmdebi@cyf-kr.edu.pl
- ⁴ Department of Medical Physiology, Faculty of Health Sciences, Jagiellonian University Medical College, 31-531 Cracow, Poland; joanna.bonior@uj.edu.pl (J.B.); jolanta.jaworek@uj.edu.pl (J.J.)
- ⁵ Department of Theory of Sport and Kinesiology, Faculty of Physical Education and Sport, University of Physical Education, 31-571 Cracow, Poland; tadek@ambrozy.pl
- ⁶ Department of Pharmacology, Faculty of Medicine, Jagiellonian University Medical College, 31-531 Cracow, Poland; rafal.olszanecki@uj.edu.pl
- ⁷ Department of Clinical Biochemistry, Faculty of Medicine, Jagiellonian University Medical College, 31-531 Cracow, Poland; mbkusnie@cyf-kr.edu.pl
- ⁸ Department of Oral Surgery, Faculty of Medicine, Jagiellonian University Medical College, 31-531 Cracow, Poland; tomasz.kaczmarzyk@uj.edu.pl
- ⁹ Department of Pathology, Faculty of Medicine, Jagiellonian University Medical College, 31-531 Cracow, Poland; romatom@mp.pl
- * Correspondence: piotr.ceranowicz@uj.edu.pl; Tel.: +48-12-4211006; Fax: +48-12-4225478

Received: 21 June 2019; Accepted: 21 June 2019; Published: 24 June 2019



We would like to submit this correction to our published paper [1]. The reason for the correction is an error in the histological image presented in the article. One histological image (Figure 4C in [1]) is incorrect and for this reason it should be replaced with the correct new figure, shown below (Figure 1).

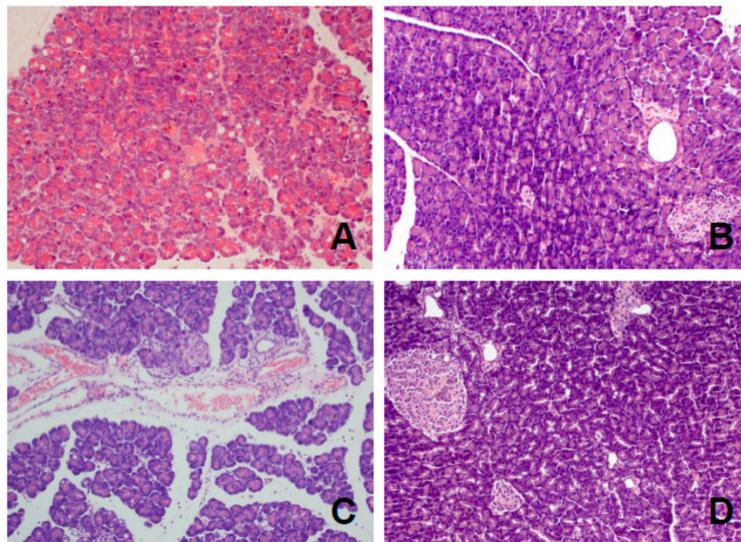

Figure 1. Representative morphological features of the pancreas observed after 14 day pancreatic reperfusion in the course of ischemia/reperfusion-induced acute pancreatitis. (A) Rats treated with saline; (B) rats treated with acenocoumarol given at a dose of 50 $\mu\text{g}/\text{kg}/\text{day}$; (C) rats treated with acenocoumarol given at a dose of 100 $\mu\text{g}/\text{kg}/\text{day}$; (D) rats treated with acenocoumarol given at a dose of 150 $\mu\text{g}/\text{kg}/\text{day}$. Hematoxylin-eosin counterstain. Original magnification 200 \times .

The abovementioned error in the original article did not have a material impact on the final results and conclusions of our papers. We apologize to our readers for this inconvenience.

Conflicts of Interest: The authors declare no conflict of interest.

References

1. Warzecha, Z.; Sendur, P.; Ceranowicz, P.; Cieszkowski, J.; Dembiński, M.; Sendur, R.; Bonior, J.; Jaworek, J.; Ambroży, T.; Olszanecki, R.; et al. Therapeutic effect of low doses of acenocoumarol in the course of ischemia/reperfusion-induced acute pancreatitis in rats. *Int. J. Mol. Sci.* **2017**, *18*, 882. [[CrossRef](#)] [[PubMed](#)]



© 2019 by the authors. Licensee MDPI, Basel, Switzerland. This article is an open access article distributed under the terms and conditions of the Creative Commons Attribution (CC BY) license (<http://creativecommons.org/licenses/by/4.0/>).